GE Healthcare

Voluson Ultrasound

Reproductive medicine

Normal anatomy



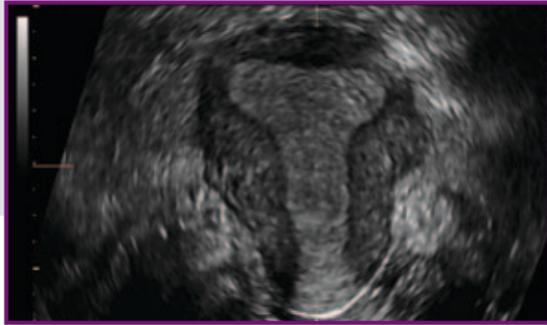

Coronal view of normal uterus

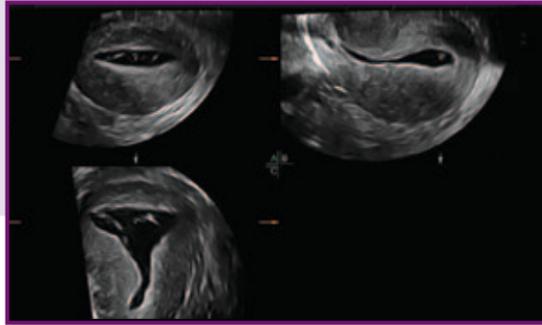

3D SonoHysteroGRAPHY

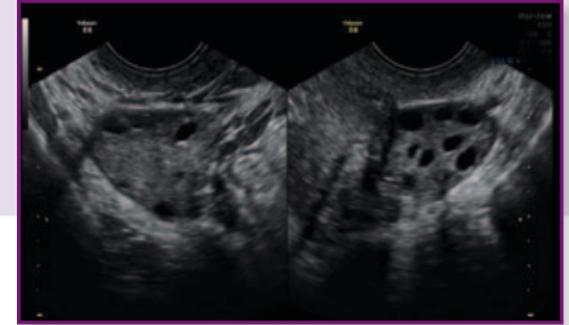

Normal ovaries

Uterine anomalies and pathology



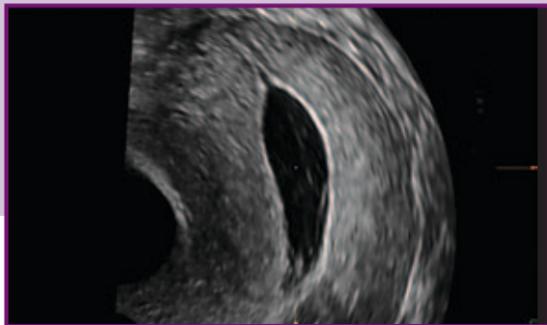

3D coronal view unicornuate uterus

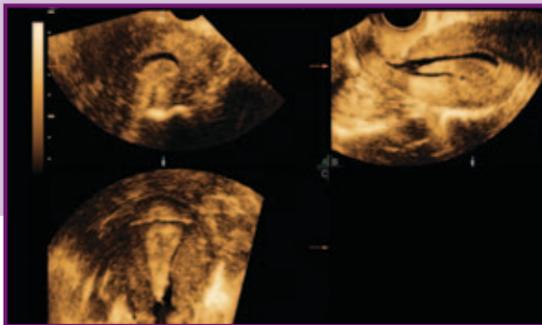

3D sectional planes uterine polyp

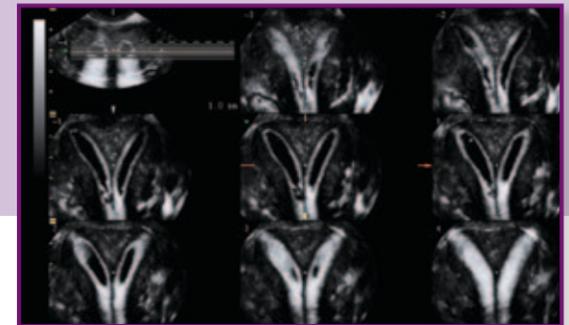

Septate uterus

Advanced diagnostic 3D technologies



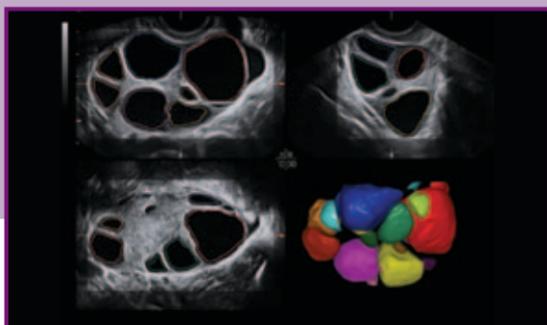

Follicle volume measurements during ovarian stimulation using SonoAVC™ follicle

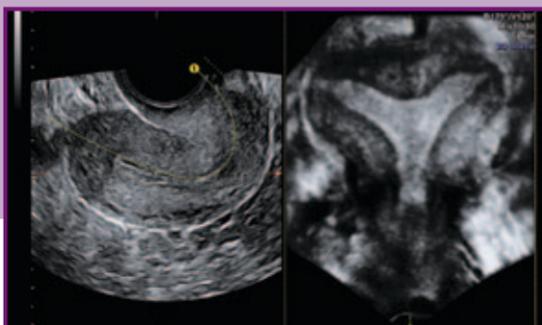

Omniview of uterus



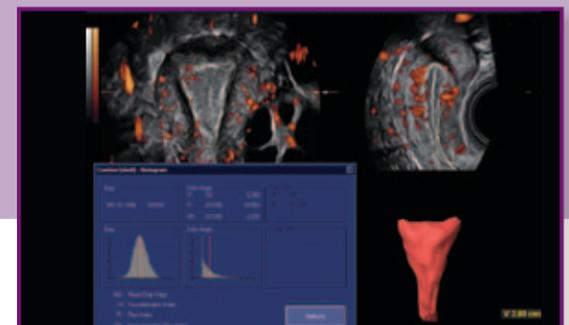

Uterine volume with power Doppler, VOCAL and vascularization flow index of endometrium

First trimester pregnancy



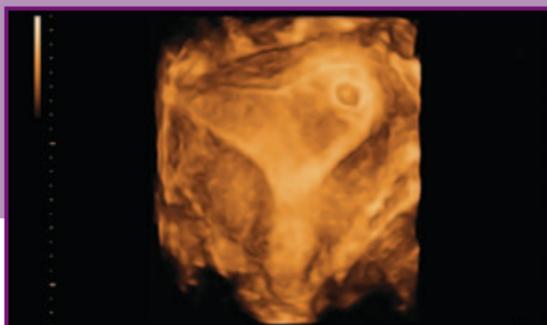

Coronal view of 5 weeks gestation



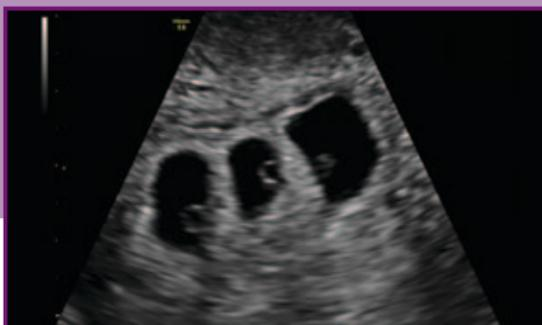

2D first trimester triplets 6 weeks



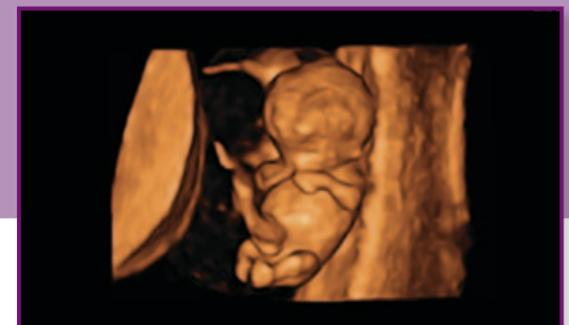

9 week fetus



28.5" (14.25")